Case Report



Colocolic Hepatic Angle Intussusception due to Ascending Colon Giant Lipoma: A Case Report and a Review of Literature

Jad J Terro, MD^1 , Salem Zguem, MD^2 , Etienne El-Helou, MD^2 , Thierry Asensio, MD^1

¹Department of Digestive Surgeries, Auch Hospital Center, Auch, France

²Department of Radiology, Auch Hospital Center, Auch , France ³Department of General Surgery, Faculty of Medical Sciences, Lebanese University, Beirut, Lebanon

Corresponding Author: Jad J Terro, Auch, France, j.terro@hotmail.com

doi: <u>https://doi.org/10.38179/ijcr.v3i1.175</u>

Abstract:

Background: Colon lipomas are rare benign lesions taking place mostly in the right colon with a female predomination. They are mainly submucosal and symptomatic when becoming more than 2 cm in size.

Case Report: This is the case of a 43 years old female patient presenting with bowel obstruction associated with colocolic intussusception due to a giant colonic lipoma. A segmental partial colectomy has been performed followed by a favorable postoperative course.

Conclusion: Giant colon lipomas presenting with intussusception is a rare finding. Surgery is the major treatment but, unfortunately, there is no clear consensus on the recommended procedure in the literature.

Keywords: colonic lipoma, colonic obstruction, intussusception, partial colectomy, review of literature, case report,

Received: 2021.12.15 Accepted: 2022.07.08 Published: 2022.09.03

Financial support: None Conflict of interest: None Patient Consent: Written consent was obtained from the patient for the publication of this case and accompanying images

Introduction

Colon Lipomas (CLs) are rare nonmalignant non-epithelial tumors composed of adipose tissue. They occur mostly in females during their fifth-sixth decade. They represent 1.8 % of all benign colonic lesions [1]. CLs arise in 90 % of cases in the submucosa, where they can be sessile or pedunculated, and 10% in the Thev are subserosa. usually asymptomatic, but as they grow more than 2 cm in size, they can manifest symptoms such as abdominal pain, hematochezia, and changes in bowel habits or even may lead to life-threatening conditions [2]. They take place mostly in the caecum, ascending colon, and sigmoid. Giant CLs (GCLs) are explained in the literature as being larger than 4 cm in size [3]. Treatment is indicated in symptomatic cases, and it depends on the location, where surgery is the mainstay in most cases [2]. Herein, we present a case of ascending colon GCL causing colocolic intussusception. treated bv partial colectomy, as well as a review of twelve recent cases and the current surgical management of right-sided CLs.

Case Report

A 43-year-old female patient with no significant medical or surgical history, was admitted to the emergency department by her family physician for intermittent cramping abdominal pain and bloating of two weeks duration. It was accompanied by some episodes of postprandial nausea and vomiting. She denied any febrile episodes, changes in bowel habits, or any blood in stools. She has a history of constipation from several years ago. She stated the occurrence of the same symptomatology five years ago that was treated medically at Upon home. presentation, she was hemodynamically stable and afebrile. She had a good general status, conscious and oriented. Her abdominal examination revealed a soft abdomen, but right-sided abdominal tenderness with guarding. There were no inflammatory signs on her blood tests or anemia. Abdomen and pelvic computed tomography scan with Intravenous (IV) contrast (Figure 1) confirmed the presence of bowel obstruction associated with right colon colocolic intussusception with 86.5 x 42.1 mm (Figures 2 and 3) intraluminal colonic lipoma, where the ascending colon is the intussuscepted element, and the transverse colon being the intussusceptum.

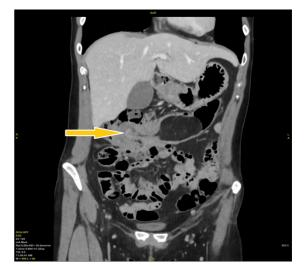

Figure 1: Colocolic intussusception at the level of right hepatic angle shown on coronal section of Computed Tomography scan with Intravenous contrast material due to a intracolonic lipoma (arrow).

An urgent exploratory laparotomy through a midline incision was performed, unveiling the existence of right/transverse colocolic intussusception at the hepatic angle due to intraluminal pedunculated colonic lipoma of the ascending colon (Figures 4 and 5). A partial colectomy (right colonic angle resection) was then carried out with terminocolocolic lateral manual (ascendingtransverse colon) anastomosis. After a total operative time of two hours, she had an uneventful hospital stay, leaving home on her sixth postoperative day tolerating a normal diet, and having normal bowel movements. The anatomy-pathology results confirmed the lipomatous aspect with no signs of malignancy. Her one month follow-up showed no significant findings.

Discussion

CLs are very well described in the literature as yellowish well delineated mostly submucosal masses ranging from several millimeters to 30 cm [4].

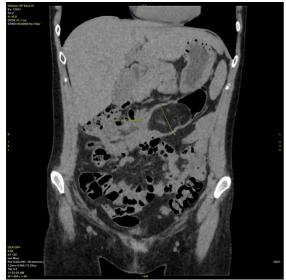

Figure 2: Coronal view of Computed Tomography showing the maximal width of the sub mucosal Giant Colonic Lipoma of 42.1 mm.

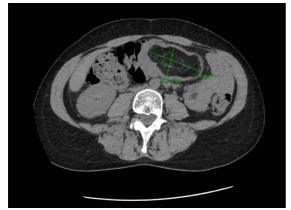

Figure 3: Abdominal Computed Tomography scan showing the colocolic intussusception at the level of right hepatic angle (arrow) and the intraluminal Lipoma (arrow).

70% of reported CLs occur in the right hemicolon, mostly occurring in the caecum while less commonly in ascending colon [2]. Many studies showed that the mean size is 5.09 cm [5]. Larger CLs are symptomatic only in 25 % of cases [6]. As they grow in size and become symptomatic, they may yield lifethreatening conditions such as intestinal obstruction, intussusception, and volvulus that necessitate urgent surgical intervention [5]. Most intussusceptions usually present as intermittent abdominal pain, change in bowel habits, and blood in stools. GCLs presenting as colocolic intussusception and causing intestinal obstruction is rare [4]. Silent CLs are usually hard to diagnose except with colonoscopy or by autopsy.

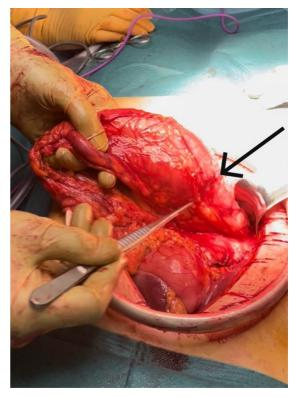

Figure 4: Image taken during Laparotomy showing the intussusception at the colon hepatic angle after its mobilization. (arrow: Colocolic intussusception).

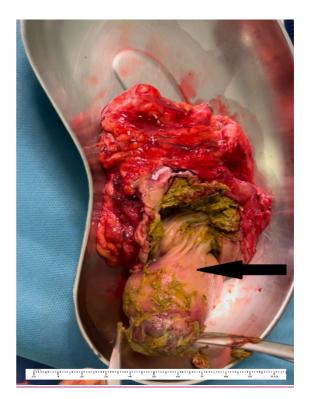

Figure 5: Partial Colectomy with the intraluminal pedunculated Giant Colonic Lipoma (arrow).

As they grow in size, GCLs can be accessible to be viewed on Computed tomography (CT) Magnetic scans. Resonance Imaging (MRI), or on abdominal Ultrasound (US) in well-experienced hands [7]. CT scans provide a very accurate description of the size and topography of the lesion [4]. When available, MRI is more sensitive in detecting intestinal lesions and adds a better idea about their nature [6]. The US can detect large-sized lesions as homogeneous and echogenic and can help in the examination of their vasculature [8]. Endoscopic US has a limited role in diagnosing CLs, although it may aid in detecting the depth of extension and may distinguish between them and other lesions such as schwannoma and leiomyoma [5]. It is hard to confirm the malignant potential without a biopsy, thus, a colonoscopy has a major role in diagnosis. Indeed, as with almost all causes of intussusception, CLs colocolic intussusception preoperative diagnosis is not always easy [6].

Treatment of CLs depends on their size, malignancy place. and suspicion. Symptomatic cases are usually treated by resection. Pedunculated submucosal CLs lesser than 2 cm are easily handled by endoscopic resection [9]. Larger CLs are nowadays approached by new endoscopic techniques to achieve complete resection in cases as long as the pedicle is free of muscular or serosal layers [10]. Otherwise, sessile lesions are difficult to ensnare, so their resection poses a high risk of perforation [6]. Adults' intussusception treatment usually includes surgical resection yet 30 % of lead points can be malignant [7]. Surgical intervention is indisputable for the treatment of large CLs presenting with surgical emergencies such as intussusception/intestinal obstruction, as well as with the suspicion of malignancy, CL's surface ulceration, size > 4 cm, extension into muscular or serosal layers, and absence of clear pedicle [1,3,5]. Among the twelve of the recently reported rightsided CLs cases in the literature (Table 1), right hemicolectomy was the most utilized method.

Other methods include partial segmental colectomy, ileo-caecectomy, and excision through colonotomy are equally reported in the literature [1]. Hence, there is no clear consensus on the surgical procedure. While preferring radical treatment in suspicious giant right CL cases to avoid a second limited segmental partial intervention, colectomy is still considered to limit morbidity [3]. Certainly, there is no data available on surgical resections in treating right colon intussusceptions or giant CLs. Taking into account the anastomotic leaks, should we go for the right hemicolectomy with ileocolic anastomosis? In managing right colon cancers, right hemicolectomy with ileocolic anastomosis, with a preference for mechanical, has been correlated with a lesser rate of anastomotic leaks when compared to colocolic anastomosis in segmental colectomies [11]. According to Marinello et al, ileocolic anastomosis has a 7.2% anastomotic leak risk in comparison to 5.2% in colocolic anastomosis [12].

Besides conventional laparotomy, lesser invasive approaches have been realized through mini-laparotomy, laparoscopy, and laparoscopic-assisted procedures coupled with a better tolerated postoperative course [6]. CLs recurrences after surgical resection have not yet been documented [5].

Conclusion:

Right GCL is a rare phenomenon that may cause gastrointestinal complications such as intussusception leading to intestinal obstruction. Computed Tomography scanning indisputably helps in preoperative diagnosis as well as colonoscopy in nonurgent cases. Apart from this case report and the review of literature of several similar cases, surgical treatment through right hemicolectomy is the most utilized intervention. In the absence of clear recommendations about the choice of the surgical method in literature, more case reports and reviews are needed.

References

1. Crocetti D, Sapienza P, Sterpetti AV, et al. Surgery for symptomatic colon lipoma: a systematic review of the literature. Anticancer Res. 2014;34(11):6271-6276. PMID: 25368224.

2. Kwag SJ, Choi SK, Jung EJ, et al. Surgical strategy for colonic intussusception caused by a giant colonic lipoma: a report of two cases and a review of the literature. Ann Coloproctol. 2014;30(3):147-150. PMID: 24999467.

https://doi.org/10.3393%2Fac.2014.30.3.147

3. Ozen O, Guler Y, Yuksel Y. Giant colonic lipoma causing intussusception: CT scan and clinical findings. Pan Afr Med J. 2019;32:27. Published 2019 Jan 16. PMID: 31143332.

https://doi.org/10.11604%2Fpamj.2019.32.2 7.18040

4. Ozen, O., Guler, Y., & Yuksel, Y. Giant colonic lipoma causing intussusception: CT scan and clinical findings. Pan Afr. med. j.[Internet]. 2019 [cited 2019 Dic 8]; 32: 27. PMID: 31143332. https://doi.org/10.11604%2Fpamj.2019.32.2 7.18040

5. Farfour AN, AbuOmar NA, Alsohaibani FI. Large lipoma of the ascending colon: a case report and review of literature. J Surg Case Rep. 2020;2020(9):rjaa354. Published 2020 Sep 17. PMID: 32968480. https://doi.org/10.1093%2Fjscr%2Frjaa354

6. Yaman İ, Derici H, Demirpolat G. Giant colon lipoma. Ulus Cerrahi Derg. 2013;31(2):102-104. Published 2013 May 28. PMID: 26170744. https://doi.org/10.5152/ucd.2013.15

7. Nebbia JF, Cucchi JM, Novellas S, Bertrand S, Chevallier P, Bruneton JN. Lipomas of the right colon: report on six cases. Clin Imaging. 2007;31(6):390-393. PMID: 17996601 10.1016/j.clinimag.2007.06.021. https://doi.org/10.1016/j.clinimag.2007.06.02 1

8. Cordeiro J, Cordeiro L, Pôssa P, Candido P, Oliveira A. Intestinal intussusception related to colonic pedunculated lipoma: A case report and review of the literature. Int J Surg Case Rep. 2019;55:206-209. PMID: 30771623 10.1016/j.ijscr.2019.01.042.

https://doi.org/10.1016%2Fj.ijscr.2019.01.04

9. Böler DE, Baca B, Uras C. Laparoscopic resection of colonic lipomas: When and why?. Am J Case Rep. 2013;14:270-275. Published 2013 Jul 24. . PMID: 23901354. https://doi.org/10.12659%2FAJCR.889247

10. Atmatzidis S, Chatzimavroudis G, Patsas A, et al. Pedunculated cecal lipoma causing colo-colonic intussusception: a rare case report. Case Rep Surg. 2012;2012:279213. PMID: 23259130. https://doi.org/10.1155/2012/279213

11. Goulder F. Bowel anastomoses: The theory, the practice and the evidence base. World J Gastrointest Surg. 2012;4(9):208-213. PMID: 23293735. https://doi.org/10.4240/wjgs.v4.i9.208

12. Marinello FG, Baguena G, Lucas E, et al. Anastomotic leakage after colon cancer resection: does the individual surgeon matter?. Colorectal Dis. 2016;18(6):562-569. PMID: 26558741.

https://doi.org/10.1111/codi.13212

13. Abid, M., Mzali, R., Feriani, N., Guirat, et al. Un lipome colique à l'origine d'une invagination intestinale aiguë chez l'adulte à propos d'un cas. Journal de l'Information Médicale de Sfax, 32. 2009.

14. Peters MB Jr, Obermeyer RJ, Ojeda HF, et al. Laparoscopic management of colonic lipomas: a case report and review of the literature. JSLS. 2005;9(3):342-344.PMID: 16121884.

15. Mouaqit O, Hasnai H, Chbani L, et al. Pedunculated lipoma causing colo-colonic intussusception: a rare case report. BMC Surg. 2013;13:51. Published 2013 Oct 30. PMID: 24171703. https://doi.org/10.1186/1471-2482-13-51 16. Goyal V, Ungsunan P. Lipoma of the colon: should asymptomatic tumors be treated? [published correction appears in Am Surg. 2013 Mar;79(3):335. Goya, Vinay [corrected to Goyal, Vinay]]. Am Surg. 2013;79(1):E45-E46. PMID: 23317607.

Appendix:

Name	Age/sex	Lesion location	Size	Type of surgery
Abid et al ¹³	77/F	Ascending colon	6 cm	Right hemicolectomy
Farfour et al⁵	56/F	Ascending colon	4 cm	-
Yaman et al ⁶	56/F	Proximal transverse colon	8 cm	Laparoscopic right hemicolectomy
Cordeiro et al ⁸	69/M	Hepatic flexure	5 cm	Right hemicolectomy
Kwag et al ²	54/F	Ascending colon	5.5 cm	Laparoscopic Right hemicolectomy
Boler et al ⁹	74/M	Caecum	7.2 cm	Laparoscopic Right hemicolectomy
Boler et al ⁹	65/M	Caecum	3.5 cm	Laparoscopic ileocecectomy
Peters MB et al ¹⁴	62/F	Ascending colon	3.8 cm	Segmental colon resection
Atmatzidis et al ¹⁰	34/F	Caecum	6cm	Right hemicolectomy
Ozen et al ⁴	30/F	Ascending colon	5 cm	Right hemicolectomy
Mouaqit et al ¹⁵	55/M	Ascending colon	4.5 cm	Right hemicolectomy
Vinay et al ¹⁶	68/F	Hepatic flexure	6 cm	Right hemicolectomy

Table 1: Review of 12 recent cases of right colon lipomas and their surgical management.